







Govind Ballabh Pant  
 Institute of Post Graduate Medical Education & Research (GIPMER)  
 1, Jawahar Lal Nehru Marg, New Delhi - 110 002

**OUT PATIENT REGISTRATION CARD**

186341

43

AD Registrar (H/O) /  
 PBI - 1/2019

Dr. [Handwritten Name]

Dr. [Handwritten Name]

10/11/2019

Mobile / Ph. No. :

DATED :

PROVISIONAL DIAGNOSIS :

Blood Group \_\_\_\_\_

INVESTIGATIONS :-

EXAMINATION :

TREATMENT :

Cholelithiasis

Large LV - ASD 9mm,  
 PAPV, RDPV → ESVC  
 mod TR, dilated A/EV  
 LSVC → CS, mod IAA  
 good B/V laterally

WS: P<sub>2</sub> loud

nl

Cholelithiasis

met 98

low

X5 - bypass

Sl. No.	Name of Medicine	Unit for Supply	Quantity	Remarks	Date of Issue

Echo SR  
 [Signature]

4 Nov 2019

[Signature]



Govt. of National Capital Territory of Delhi

गोविन्द बल्लभ पन्त  
स्नातकोत्तर आनुवंशिक विज्ञान एवं अनुसंधान संस्थान  
1, जवाहरलाल नेहरू मार्ग, नई दिल्ली - 110002

**Govind Ballabh Pant Institute**  
of Post Graduate Medical Education & Research (GIPMER)  
1, Jawahar Lal Nehru Marg, New Delhi - 110002

**OUT PATIENT REGISTRATION CARD**

PATIENT'S COPY  
011-22233001  
011-22234342



186341

20/2/20

Dr. Vithwal 409  
wed

Rach. Verma 10/F  
no. Pan

Dr. Pratap Garg  
Mobile / Ph. No.: up

REGISTRATION  
19 FEB 2020

DATED :

PROVISIONAL DIAGNOSIS :

Blood Group \_\_\_\_\_

INVESTIGATIONS :-

- HEMOGLOBIN
- TLC
- DLC
- ESR
- BLEEDING TIME
- CLOTTING TIME
- PLATELET COUNT
- PROTHROMBIN TIME
- URINE (RM)
- URINE (UC)
- STOOL (RE)
- STOOL (OCULT BLOOD)
- MISC
- LIVER FUNCTION TEST
  - S. BILIRUBIN TD
  - AST/ALT
  - ALKALINE PHOSPHATE
  - S. PROTEIN TD
  - S. AMYLASE
- HIV
- HSAg
- ANTI HSC
- ANI HCV
- KIDNEY FUNCTION TEST
  - S. UREA / S. CREATININE
- LIPID PROFILE
  - TOTAL CHOLESTEROL
  - HDL / LDL / VLDL / TG
- BLOOD SUGAR
  - FASTING / RANDOM / PP
- S. ELECTROLYTE
- X-RAY
- ULTRASOUND
- CT SCAN
- MRI
- ECG
- 2D ECHO / DOPPLER
- TMT
- FILTER
- EEG / EMG
- OTHER

19/02/20

ASD + PAPV  
cysts & varicoel  
bronchiectatic changes  
in both lungs  
B/L crepts ⊕ on  
auscultation

TREATMENT :

नाम Name of Medicine	खुराक Dose	आवृत्ति Frequency	समय Time	टिप्पणी Remarks
Syr Azithromycin	500 mg	1x	OD	
Syr Buthlexic	100 mg	2x	BD	
Syr Asthalin	5 ml	2x	BD	
7. Curisacel	10	1x	OD	

Pneumologist + op 1/20

Pneumologist op 1/20

for control of asthma

Pneumologic

16.3/20

IPAC - 4/5 -  
for surgical clearance

Ad

CT scan

+ 1-20



INVESTIGATIONS

TEST	RESULT	TEST	RESULT
Hb	13.8 gm/dl	Urea	24
WBC	5400/mm <sup>3</sup>	Creat	0.5
PLT	19,000	BUN	0.5
S. Creatinine		SGOT/PT	0.5
ASD/CRP		SGPT	0.8
BL Culture		ALP	204
BL Group		TP	7.5
HBs Ag		AES	4.7
CT		NaT	149
OT		K <sup>+</sup>	4.8

BGKH: +ve

URINE

RE MICRO

URINE C/S

Others

INR - 1.2  
 HBsAg } -ve  
 HCV  
 HIV

ASO = 10.7  
 CRP = 1.0

CXR 2-D Echo EFM

ECHO - SV- ASD (+)  
 RA/RV dilated

TMT MV: Trivial MR morphology (+)  
 AV: (+)  
 PY: mild PR PA mean 230, Annulus = 2.4

HOLTER  
 EPIINTERVENTION  
 CATH & ANGIO  
 LMCA  
 LAD  
 LCA

TREATMENT ADVISED  
 Syp Azithromycin 5 ml OD x 5 days  
 Syp Bromhexate 5 ml BD x 5 days  
 Syp Asthalin 5 ml QDS x 5 days  
 T. Lactulose 1/4 tab OD x 15 days

Follow up in paediatric OPD in LNJP H-spital  
 FOLLOW UP TO ATTEND CARDIOLOGY CLINIC (ROOM NO. 409)  
 Follow up in CTVS OPD - 409 after resolution of congestion & ECG

JR - RESIDENT SENIOR RESIDENT  
 In case of Emergency contact: 2323545

19/2/20  
 kindly make new file of CUS  
 409

Dr. Vikram  
 SUNITA  
 20-08-2017



04/03/20

1.0  
19/2/20



DEPARTMENT OF CARDIOLOGY  
डॉ. विनय बल्लभ पन्त स्माराकोसर आयुर्विज्ञान शिवा एवं अनुसंधान संस्थान  
GB PANT INSTITUTE OF POST GRADUATE MEDICAL  
EDUCATION & RESEARCH (GIPMER)  
GOVT. OF NCT OF DELHI

CTIS  
12/2

18/2/20

DISCHARGE SUMMARY

Dr V m Betigeri  
CONSULTANT

नाम Name: RACHI VERMA  
उम्र Age: 10  
लिंग Sex: Female  
वा.सं.वि.सं. OPD No.: 1862

भर्ती की तिथि Date of Admission: 31/1/20  
घुट्टी की तारीख Date of Discharge: 07/2/20  
सी.आर.नं. CR No.: 474802  
वाड़ नं. Ward No.: 29

रिपोर्ट Diagnosis: SV-ASD + PAPVC + Double SVC

कार्डिएक कैथ नं. Cardiac Cath No.: -  
एनजीओ नं. ANGIO No.: -  
तारीख Date: -

पेसमेकर Pacemaker: -  
दिनांक Date: -  
टाइप Type: -  
पी.एम.सी.नं. PMC No.: -

क्लिनिकल नोट  
Clinical Notes

Breathing difficulty x 2 years

Chest pain x 4 months

CT pulm. Angiography: SV-ASD c PAH, PAPVC, Double SVC, mPA dilated ~33 mm c root-to-pulm ratio < 1. Double SVC. Left SVC is

अस्पताल में भर्ती के दौरान इलाज  
Treatment given & course during Hospital stay

draining into RA via dilated coronary sinus, right superior pulm. vein is seen draining into SVC

Patient is discharged because of poor respi. system persistent crepts (+) over chest on auscultation. C

डिस्चार्ज के समय अवस्था  
Condition at Discharge

Hemodynamically stable

CECT chest.

पी.टी.ओ.  
P.T.O.







DEPARTMENT OF CARDIOLOGY  
 ECHOCARDIOGRAPHY & DOPPLER REPORT

Name: Suryaj Age & Sex: 17 OPCR No: 439013 ECG No: 311/20  
 Doctor: Dr. Suresh Date: 31/1/20  
 Clinical Diagnosis: Echo done by Dr. Suresh

Measurements

LA/Ao	LVIDd/LVIDs	FS	EF (m-model)
RVID	IVSd/IVSs	PWTd/PWTs	RA
SVC	IVC/IVCx	MPA	LPA
RPA	As Ao	Des Ao	MVA
ASD/VSD/PDA		LV Mass	2D-LV Volumes

T. R.

2D Echo Description

Valves: SS, LC  
3PV → LA  
IVC → RA  
 Chambers: TV Annulus = 37 30 mm

Doppler Data

MV

AV

PV

HR

PA pressure

Septal Wall Motion

MV Annulus = 23 mm

CO

PV Annulus = 13.7 mm

Mass/Veg/thrombus/other

MPA = ~~12.5~~ = 12.5 mm

Others:

RPA = 9 mm

Final Impression

LPA = 9 mm

Adequately [ RV vol = 35 ml  
 LV vol = 44 ml  
 Plan: Biventricular



भारत सरकार  
GOVERNMENT OF INDIA



RACHI VERMA

RACHI VERMA

जन्म तिथि/ DOB: 01/07/2011

महिला / FEMALE



7998 2337 6048

मेरा आधार मेरी पहचान



भारतीय विशिष्ट पहचान प्राधिकरण  
UNIQUE IDENTIFICATION AUTHORITY OF INDIA

पता:

C/O सीता पटेल, 114, पूरे  
बंसी, प्रतापगढ़,  
उत्तर प्रदेश - 230132

Address:

C/O Seeta Patel, 114, Pure Bansi,  
Pratapgarh,  
Uttar Pradesh - 230132

7998 2337 6048

---

MERA AADHAAR, MERI PEHACHAN









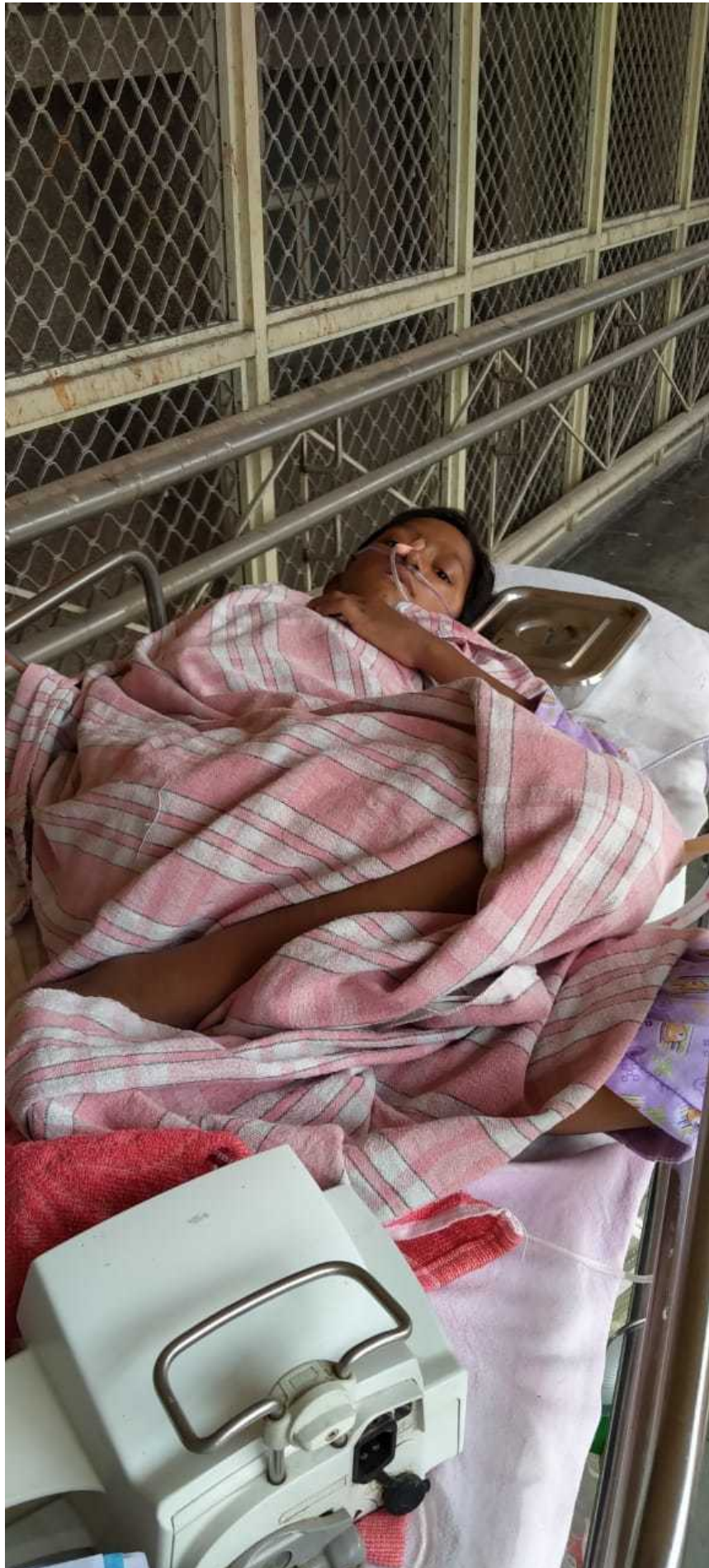

Department of Cardiology  
Cardiac Catheterization Report

Name: Cathy Wilson Age/Sex: \_\_\_\_\_ Consultant No: \_\_\_\_\_

Team: \_\_\_\_\_ Cath No: \_\_\_\_\_ Angio No: \_\_\_\_\_ Date: \_\_\_\_\_

Clinical Diagnosis: \_\_\_\_\_

Pre-cath Echo: \_\_\_\_\_

Procedure: Angio done @ RPA + SFSA

Route: RPA Diagnostic Catheter: Signant 5F / SFSA Heparin: 25000

Catheter course: \_\_\_\_\_

RV angio: \_\_\_\_\_

PA: \_\_\_\_\_

LV Angio: \_\_\_\_\_

Aortic root angio: at DTA → a MAPCA aneurysm  
draining into RV

Descending aortogram: \_\_\_\_\_

Other details: we tried to hook but could not  
get full anem

Post Procedure Instructions

- Immobilize limb X 6 hrs.
- Watch for Distal Pulse, BP.
- Inform SOS
- Resume oral intake after \_\_\_\_\_ hours

so. coiling ~~couldn't~~ can  
has not been done

Senior Resident [Signature]

Consultant

