



REDMI NOTE 6 PRO
MI DUAL CAMERA



Govt. of National Capital Territory of Delhi

गोविन्द बल्लभ पंत
स्वास्थ्य सेवा विभाग
1, Jawahar Lal Nehru Marg, New Delhi - 110002

Govind Ballabh Pant Institute
of Post Graduate Medical Education & Research (GIPMER)
1, Jawahar Lal Nehru Marg, New Delhi - 110002

PATIENT'S C

011-232330
011-232342

PAC No
271A

20/8/19



OUT PATIENT REGISTRATION CARD

Dr. Suresh Agarwal (MD)

Mob. 38

M/CNS

DOB - 20 Feb 1
wt - 4kg.

Aspergillus or mold infection

30/7/19

Dr. Suresh Agarwal (MD)

M/5m

Mobile / Ph. No.:

- DATE: 30/7/19
- INVESTIGATIONS -
- HAEMATOLOGY
- U.C
- U.SG
- ECG
- BLEEDING TIME
- CLOTTING TIME
- PLATELET COUNT
- PROTHROMBIN TIME
- URINE (R/S)
- URINE (S/S)
- STOOL (R/S)
- STOOL (COCAIT BLOOD)
- MISC.
- LIVER FUNCTION TEST
- S. BILIRUBIN TD
- AST /ALT
- ALKALINE PHOSPHATE
- S. PROTEIN TD
- S. AMYLASE
- CHV
- PHSING
- ANTI-HB
- AGE HCV
- KIDNEY FUNCTION TEST
- S. UREA / S. CREATININE
- LIPID PROFILE
- TOTAL CHOLESTEROL
- HDL / LDL / VLDL / TG
- BLOOD SUGAR
- FASTING / RANDOM RP
- ELECTROLYTE
- X-RAY
- ULTRASOUND
- CT SCAN
- MRI
- ECG
- 2D ECHO / DOPPLER
- TMT
- HOLTER
- EEG
- ZOON

PROVISIONAL DIAGNOSIS:

EXAMINATION:

TREATMENT:

Blood Group

Large MIA SAUSD / ASD
Low RVOI obs / confluent PA

Fibro Ar. Lafal (24/7/19)
Large USD + fenestrated OS-MSD
(L-R shunt), Low RVOI obs.

Risk of morbidity / mortality
due to large aneurysm dist
explained to the parents.
Patient free to go elsewhere
Prol. Ar. msd / Lafal surgery for treatment.

Serial No.	Name of Medicine	Serial No.	Strength	Quantity	Unit
1	Tas Uptax	1mg	Tab.		
2	Aspirin				
3	Sqf Fe fol Z	1ty	Bo.		
4					
5					
6					
7					
8					
9					
10					

Recit

D-419 1° PAC
for CT ayo

ASO/CRP



Govt. of National Capital Territory of Delhi

गोविन्द बल्लभ पन्त
स्नातकोत्तर आधुनिक शिक्षा एवं अनुसंधान संस्थान
1, जवाहरलाल नेहरू मार्ग नई दिल्ली-110002

Govind Ballabh Pant Institute

of Post Graduate Medical Education & Research (GIPMER)
1, Jawahar Lal Nehru Marg, New Delhi - 110002

PATIENT'S COPY

011-23233001
011-23234242



एक बदन स्वास्थ्य ही अर्थ

OUT PATIENT REGISTRATION CARD

170638

(1135) Dr. S. Kattumia / Dr. Sarkar

FSI - 2 PM

Aashirwad / madhusudan

4 1/2 mg

R. Rakesh Nigam

Mobile / Ph. No.:

DATED :

PROVISIONAL DIAGNOSIS :

Blood Group _____

INVESTIGATIONS :-

- HAEMOGLOBIN
- TLC
- DLC
- ESR
- BLEEDING TIME
- CLOTTING TIME
- PLATELET COUNT
- PROTHROMBIN TIME
- URINE (R/M)
- URINE (C/S)
- STOOL (R/E)
- STOOL (OCULT BLOOD)
- MISC
- LIVER FUNCTION TEST
 - S. BILIRUBIN T/D
 - AST / ALT
 - ALKALINE PHOSPHATE
- S. PROTEIN T/D
- S. AMYLASE
- HIV
- HBsAg
- ANTI HBC
- Anti HCV
- KIDNEY FUNCTION TEST
 - B. UREA / S. CREATININE
- LIPID PROFILE
 - TOTAL CHOLESTEROL
 - HDL / LDL / VLDL / TG
- BLOOD SUGAR
 - FASTING / RANDOM / PP
- S. ELECTROLYTE
- X-RAY
- ULTRASOUND
- CT SCAN
- MRI
- E.C.G.
- 2D ECHO / DOPPLER
- TMT
- HOLTER
- E.E.G / E.M.G.
- Others

EXAMINATION :

ACID / DMUSO / ASA

C/o: Taclypnea

ATC -

PSM +

Adw

• trap fumped o/s wall & am

trap A to Z (wall am)

TREATMENT :

दवाई का नाम Name of Medicine	खाली पेट Empty Stomach	खाली Stomach	दोपहर Dinner	रात का Dinner
1.				
2.				
3.				
4.				
5.				
6.				
7.				
8.				

20-echo

U25

ECHO 12/7/19

2 PM
neg. no. 3



Govt. of N.C.T. of Delhi
 गोविन्द बल्लभ पन्त स्नातकोत्तर आयुर्विज्ञान शिक्षा एवं अनुसंधान संस्थान
 GOVIND BALLABH PANT INSTITUTE OF POST GRADUATE MEDICAL EDUCATION & RESEARCH (GIPMER)
 1, Jawahar Lal Nehru Marg, New Delhi-110 002



Pre Anaesthesia Checkup (PAC Form)

Name: Aashirwad
 Age/Sex: MS/M
 Diagnosis: MS/M
 Proposed Surgery:

Unit Dr. Saket
 Blood Group

C.R.No./OPD No. 170638
 Ward/OPD

Date 20/8/19
 PAC No. 2717

History:
 Cough +
 Expectoration +
 Dyspnoea - +
 COPD
 Smoking/Alcohol
 Previous Surgery -ve
 Drug Allergy
 Drug Therapy

Chest Pain
 Palpitation
 Syncope
 Oedema
 Cyanosis

Seizures
 Paresis
 Jaundice
 Tuberculosis
 Fever

Immunisation done
 Hepatitis
 Hypertension
 Diabetes
 CAD
 Bleeding Disorders

Examination:
 Pulse 100/min
 Oral hygiene: Good/Poor
 M.P.G.C./I/II/III/IV

B.P. -
 Loose Tooth -

Wt 5 Kg
 Artificial Denture +/-

Build: Good/Poor/Average
 Intubation Difficulty

Systemic Examination:
 Resp. System: 3/4/2/0
 CVS 2/2/0
 CNS
 GIT

Investigations:

Hemogram:

Hb 11.5 TLC 15500 DLC P 36 L 59 M 04 E 01 ESR
 Platelets 4.02 BT CT PT/INR 0.9 (Cont. Sec.)

Biochemistry

LFT: Bilirubin 0.3 SGOT 44 SGPT 27 ALP PO, ase 21g
 Proteins 6.6 Alb 4.0
 KFT: Urea 35 Creatinine 0.3 Serum Na/K 132/5.1

Others:

Blood Sugar (F) (Random) 103 (PP) -
 ASD < 20 CRP strongly Positive Hbs Ag +/- HCV +/-
 ECG HIV +/-

Echocardiography: Large VSD / funnel shaped VSD / ASD / LA & LV dilatation
 Angiography
 Pulmonary Function Tests
 X-ray Chest cardiomegaly
 Any Other Remarks:

ASA Grading I/II/III/IV/E

Adverse:
 Nil By Mouth
 Premedication
 Review PAC

Name: A. K. Sharma
 Signature: [Signature]
 Designation: SR





70
30/7/19

DEPARTMENT OF RADIOLOGY & IMAGING
गोविन्द वल्लभ पंत स्नातकोत्तर आयुर्विज्ञान शिक्षा एवं अनुसंधान संस्थान
GB PANT INSTITUTE OF POST GRADUATE MEDICAL
EDUCATION & RESEARCH (GIPMER) (GOVT. OF NCT OF DELHI)



D9

REQUISITION / INSTRUCTIONS CONSENT FORM FOR CT SCAN

Incomplete form will not be accepted

Name of Patient Aashirwad	Age 5m	Sex m	Ward	Bed No.	Unit	C.R. No.
Head of the unit Dr Saket	OPD 170638		OPD No 170638	Date 30/7/19		

Exact part to be examined
CT Pulmonary Angiography

Personal History : History of heart disease / renal impairment / previous surgery infections / allergy to iodinated contrast / any other allergy.

LMP (Wherever applicable)	Short Clinical History and duration of illness / Clinical diagnosis. Large M/A SAUSD/MP Dev RVOT obs (confluent P.A)
---------------------------	--

Result of Previous Investigations: (Please send hard copy images of previous radiologic examination with this form)

Please issue DVD

Whether paid or free:

Justification for free recommendation:
Photocopy of NFSE

Signature of Referring Consultant with Stamp

preet

**BLOOD UREA
& CREATININE**

Signature of HOD Radiology (For Free Cases Only)

28-07-19
Signature of MS with stamp (For Free Cases Only)

INSTRUCTIONS ROOM NO. AT 2.00 AM

- Appointment is fixed on _____ at _____
- The patient should be fasting for at least six Hours / overnight.
- Charges _____ to be deposited at Main Enquiry Reception, GIPMER on the same day/
- Patients who are on some medications should take the morning does with a sip of water.
- PAC to be in GIPMER in Room No. **(419)** / Ward.

A40
खाली पेट



LOK NAYAK HOSPITAL

NEW DELHI - 110002

लोक नायक अस्पताल

नई दिल्ली - 110002

GOVERNMENT NATIONAL CAPITAL TERRITORY OF DELHI

ACCIDENT & EMERGENCY DEPARTMENT
CASUALTY CARD

EPBX No. - 23233400, 23232400
Casualty No. 23233352
M.S. Office Fax No. 23232370
E-mail: info@lnhdelhi@gmail.com
lnh@lnhdelhi.in

Name	ASHERVAD	Sex	M	Age	4 M	Date	03 JUL 2019	EM No.	113131799
S / D / W of	S/O : MADHUSUDAN TIWARI	Marital Status		Patient Brought By		Time	1:45 PM	MLC / Non MLC	NON-MLC
Address	MANIK PARASI GORARI KARAKAT, BIHAR						Contact No.		
Religion		Nationality	INDIAN	Occupation		APL	BPL	Monthly Income	
Referred From			Referred to Deptt.						

Provisional Diagnosis :			MLC Sheet No. :	
INVESTIGATIONS	CLINICAL NOTES		TREATMENT ADVISED	
Haematology Hb / TLC / DLC ESR Platelet Count BT / CT / PT PS	<p>ct 4-815</p> <p>SPO₂ - 90% at RT</p> <p>P-R - 120b/m</p> <p>Temp 99°F.</p> <p>o/e</p> <p>CRS - S₁S₂ ⊕</p> <p>chnt - B/L A E ⊕</p> <p>PM VSD & PS with ASD</p>		<p>c/o - Loose motions</p> <p>- Vomiting x 3 days.</p> <p>- fever</p> <p>Refer to Paeds Em. (ward 14)</p>	
URINE EXAM Sugar Alb Microscopy C/S				
BIO-CHEMISTRY CGI BI Sugar F / PP / R Glycosylated Hb. BI Uria S. Creatinine S. Uric Acid S. Electrolytes S. Calcium S. Phosphorus Lipid Profile LET S. Bilirubin / T / D / I SGOT (ALT) SGPT (AST) S. ALK. Phosp S. Protein Total A/B Globulin AG Ratio Prothrombin Time / INR				
RADIOLOGY X-Ray Chest USG CT Scan / MRI	<p>outside Echo</p> <p>Refer to Paeds Em. (ward 14)</p>			
MICROBIOLOGY HbsAg HIV ASO CRP S. Widal Blood C/S ST5				
OTHERS ECG ECHO ABG Blood Group	<p>no dehydration</p> <p>Refer to WLD.</p>			

एक सार्वक वचन की शुरुआत, परिवार नियोजन के साथ विश्व जनसंख्या दिवस ११ जुलाई २०१८



Scanned with
CamScanner

4/7/2019
2:10 PM

4.4 kg

Loose stools x 2 1/2 days
Vomiting
Fever

(x/clo. PM VSD
& PS ASD)

- Orally accepting ORS Well
- Passing urine
- Activity fair
- Fever spikes (102.5°F)
doc. at home

O/E: GC Abdomen 99.4°F
 PR = 140/min Febile
 RR = 55/min ScF ⊕ eye sunken
 CRT L/S drinking eagerly

AGE ± some dehydration

Resp: B/L NRRS ; No crepts/wheezes
 CVS: Pancytotic Murmur
 PLA: Soft, NT Spz on room air 98%
 L3.5cm Splen Tip palpable.
 CNS: Irritable

Adv

- 1) With ORS 340ml over 4 hrs.
- 2) Syp Emsect 2.5ml PO sos.
- 3) Syp Zinc 2.5ml OD (5ml/20mg)
- 4) With Syp fumped.
- 5) Keep ↓ observation.

6:30 PM child reawoke
 HR 124/min (37°C)
 RR 56/min 1-1-
 about mother says that this
 to chyneer present ever @ home?
 low urine 80%
 no signs of dehydration

Adv

- 1) diet and advise give
 - 2) with ORS 50ml LS
 - 3) resp. 20 (57°C) 2.5ml OD
 - 4) dengue signs explore
- 3/7/2019



G.I.S. 10/10

HR - 101/min

RR - 21/min

P/A - SOB, NT, ND

Wt 1.5 cm ↓ cm.

Exp. LUN. X.P.

CVS - 6/8 (1) PSM (1)

Chw - BAE (1), clear.

CXR - Plethora of
b/l lung field.

Adm:

- (1) syp furosemid 0.5 ml (1)
- (2) syp met (2mg/5ml) $\frac{1}{2}$ ttt 10s.
- (3) Burping explained.
- (4) Pt in cardio clinic 2pm

Friday.

Friday

LOK NAYAK HOSPITAL

NEW DELHI - 110002

लोक नायक अस्पताल

नई दिल्ली - 110002

GOVERNMENT NATIONAL CAPITAL TERRITORY OF DELHI

IPBX No. : 21211400, 21212400
 Costality No. : 21215352
 M.S. Office Fax No. : 21212870
 E-mail: info@loknaayakhospital.com
 mand@loknaayak.com

35

Name	AASIRWAD	Sex	M	Age	5 M	Date	22 JUN 2019	EM No.	113097703
S / D / W of	S/O : MADHUSUDAN TIWARI	Marital Status		Patient Brought By		Time	4:16 PM	MLC/ Non MLC	NON-MLC
Address	H- MANIK PARASI GORARI, ROHTAS TARAQKAT, BIHAR			Contact No.	9968920674				
Religion		Nationality	INDIAN	Occupation		APL	EPL	Monthly Income	
Referred From	Referred to Dep.t.								

- Provisional Diagnosis :
- INVESTIGATIONS
- Haematology
 - HB / TLC / DLC
 - ESR
 - Platelet Count
 - HT / CT / PT
 - PS
 - URINE EXAM
 - Sugar
 - Ab
 - Microscopy
 - C / S
 - BIO-CHEMISTRY
 - ECG
 - IN Sugar F / PP / R
 - Glycosylated Hb.
 - IN INP
 - U. Creatinine
 - S. Uric Acid
 - S. Electrolytes
 - S. Calcium
 - S. Phosphorus
 - Lipid Profile
 - LFT
 - S. Bilubin / T / D / I
 - SGPT (ALT)
 - SGPT (AST)
 - S. ALP, Phosp.
 - S. Protein Total
 - Ab
 - ESR
 - AG Ratio
 - Prothrombin Time / INR
 - RADIOLOGY
 - X Ray Chest
 - USG
 - CT Scan / MRI
 - MICROBIOLOGY
 - HbAg
 - HIV
 - AGD
 - CAR
 - N. Widal
 - Rhoid C/S
 - S/S
 - OTHERS
 - ECG
 - CHD
 - ABG
 - Micro Group

wt 4.8/2
 psa - 9.32
 spo2 - 89-91%
 in RA,
 ↓
 99% - 200

CLINICAL NOTES

o/o → respi distress ? VSD

o/a to Paeds Em on ay holly

MLC Sheet No. :
 TREATMENT ADVISED

[Signature]

5mth old male child brought to

90 (r) fast breathing - 7 days.

o/o - child in active nodules

out side Pcho
 2 PM VSD E PC with ASD.

5 PM
 20% Latex Sng N. H. Sng

HR - 150/min
 RR - 45/min
 spo2 - 100%
 (obso2)

Chest - BAO (+), clear
 CUS - 4/2 (+), PSM (+) at base
 P/A - SOB, NT, N/A

LLV to 3.5 cm
 Sign. / Name / Designation of Doctor
 Date & Time: 22 JUN, 2019 16:26

एक संकेत और ही प्रमाण, यहाँ पर लिखित है कि यह जानकारी सच है।
 only email my mail



Department of Cardiology
 Echocardiography & Doppler Report

Name: Pastorral Age & Sex: 44/M GPD/CR. No 170638 Echo No. _____

Doctor: Dr. Abdinayy Date: 12/7/19

Clinical Diagnosis: _____

Measurements

LA/Ao	LVIDd/LVIDs	FS	EF (m-mode)
RVID	IVSd/IVSs	PWTd/PWTs	RA
SVC	IVCi/IVCx	MPA	LPA
RPA	As Ao	Des Ao	MVA
ASD/VSD/PSA		LV Mass	2D-LV Volumes
EF	SS		

2D Echo Description

Valves
 Chambers
 Septa
 Segmental Wall Motion
 CO
 Mass/Veg/throm/bus/other
 Others:

LC
 3PL → LA
 TRC/SVC → RA
 2.5mm OSAASD
 L → R shunt
 - large S/A VSD (L → R ^{HR} shunt) DPc = 2 mm
 - 50% ASD PA pressure
subacute curved
 - moderate PS APG = 62 mmHg
 - no PDA

*By Consultant
 Pericard*

~~(C) ASD / VSD / PS~~

Large Malaligned VSD / ASD / Severe RVD + aortic
 constricted confluent PAs.



प्रार्थना पत्र

सेवा में
विजन केयर ट्रस्ट
बच्ची के इलाज हेतु निवेदन

मैं सधूसूदन तीवारी बिहार का रहने वाला हूँ। मेरा बेटा आशीषिद जो की 5 महीने का है। एक गंभीर बिमारी से पीड़ित है। इसके दिल में 2.5 MM का होल है। जिसका इलाज मैंने काफी कराया लेकिन अंत में 9b Panth अस्पताल में डॉक्टरों ने उसकी सर्जरी बता दी है। जिसका खर्च लगभग एक लाख रूपय है। मैं एक साधारण सा आदमी हूँ। जो इतनी बड़ी रकम जुटाने में असमर्थ हूँ। संस्था से मेरी विन्ती है की मेरे बच्चे के इलाज में सहायता करें। जो कागज पत्र से मैंने दे दीए हैं।

धन्यवाद

आपका आभारी
सधूसूदन तीवारी



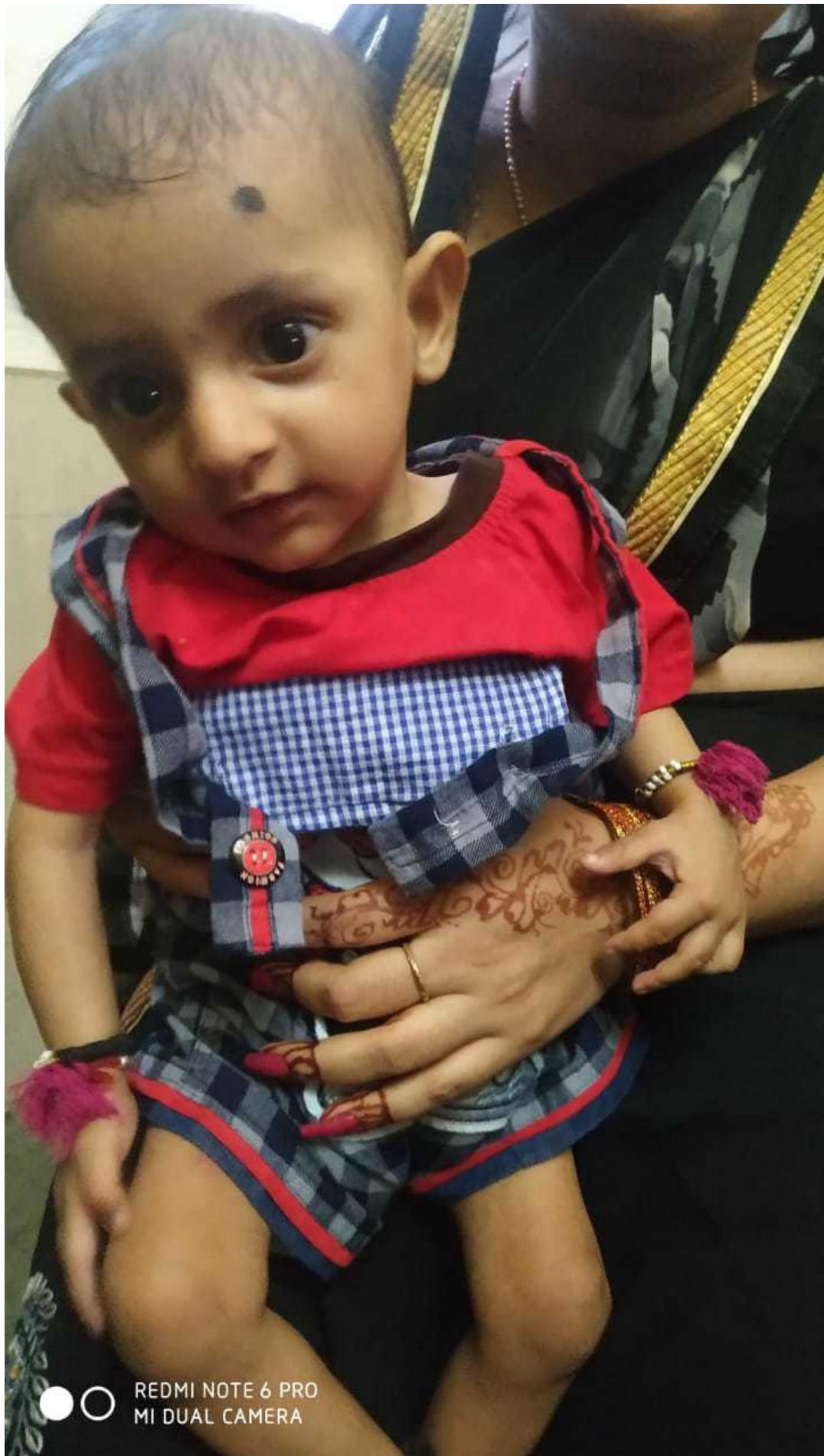

REDMI NOTE 6 PRO
MI DUAL CAMERA